REFERENCIA DA MULTIMEDIA EMPREGADA NESTE RECURSO

CAPTURA	Nome	Autoría	Repositorio / URL	Licenza
	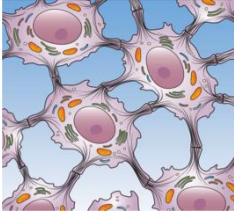 Desmosome Cell Junction	Artwork by Holly Fischer	Wikimedia Commons	This work is free and may be used by anyone for any purpose
	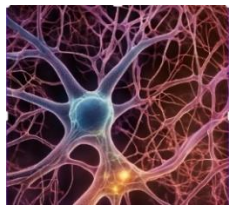 Tecido neuronal	Magic Media de Canva	Canva IA	PD
	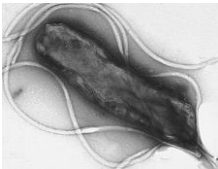 EMpilory	Yutaka Tsutsumi, M.D. Professor Department of Pathology Fujita Health University School of Medicine	Wikimedia Commons	Copyrighted free use
	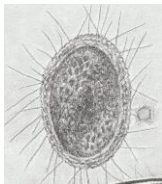 Bacteria CPR ultra pequena	De Dorita de Lucioni, Lima-Perú, inspirada en las imágenes tomográficas de Luef et al. 2015.	Wikimedia Commons	CC BY-SA 4.0,
	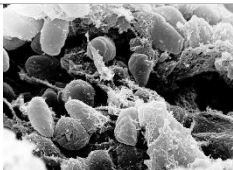 Yersinia pestis	Rocky Mountain Laboratories, NIAID, NIH	Wikimedia Commons	PD
	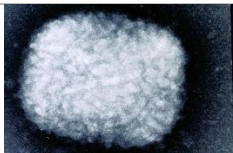 Variola Virus	Dr Graham Beards at en.wikipedia,	Wikimedia Commons	CC BY-SA 4.0,

CAPTURA	Nome	Autoría	Repositorio / URL	Licenza
	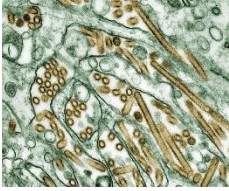 Influenzavirus A	Photo Credit: Cynthia Goldsmith Content Providers: CDC/ Courtesy of Cynthia Goldsmith; Jacqueline Katz; Sherif R. Zaki	Wikimedia Commons	https://commons.wikimedia.org/w/index.php?curid=372010
	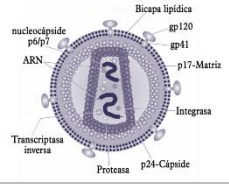 HI viri3n	De Dibujo original de Daniel Beyer. Adaptado por Luis Fernández García	Wikimedia Commons	CC BY-SA 3.0
	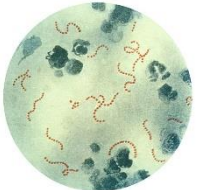 Streptococcus pyogenes (farinxite e larinxite)	This media comes from the Centers for Disease Control and Prevention's Public Health Image Library (PHIL), with identification number #2110.	Wikimedia Commons	PD
	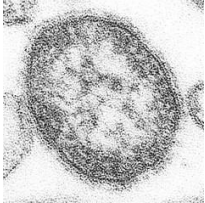 Paramixovirus (sarampelo)	CDC/ Courtesy of Cynthia S. Goldsmith; William Bellini, Ph.D. This media comes from the Centers for Disease Control and Prevention's Public Health Image Library (PHIL), with identification number #8429.	Wikimedia Commons	PD
	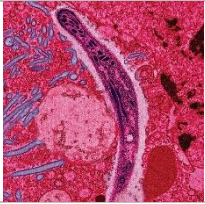 Plasmodium (malaria ou paludismo)	De image by Ute Frevort,false color by Margaret Shear	Wikimedia Commons	CC BY 2.5

CAPTURA	Nome	Autoría	Repositorio / URL	Licenza
	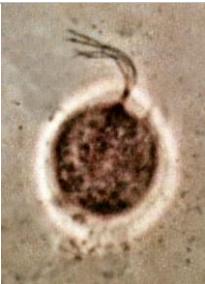 Trichomonas vaginalis (tricomoniase)	Dr Graham Beards	Wikimedia Commons	CC BY-SA 3.0
	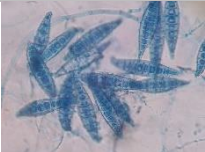 Microsporium (tiña)	De Roberto J. Galindo	Wikimedia Commons	CC BY-SA 3.0
	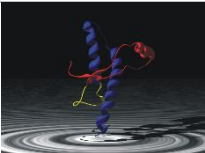 Modelo de prion de ECJ	De Cornu	Wikimedia Commons	CC BY 2.5
	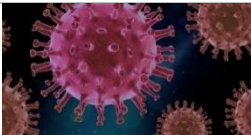 Virus-4937553_640	PIRO4D	Pixabay	PD
	 Icono obxectivos didácticos	Magic Media de Canva	Canva IA	PD
	 Imaxe HospiVital	Magic Media de Canva	Canva IA	PD
	 Sutterella megalosphaeroides	Mitsuo Sakamoto	Wikimedia Commons	CC BY-SA
	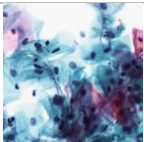 Hongos citología	Manuel Medina	Flickr	PD
	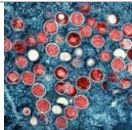 Mpox virus	NIAID Integrated Research Facility	Flickr	CC BY-SA
	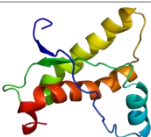 Structure of the PRNP protein	Emw	Wikimedia Commons	CC BY-SA

CAPTURA	Nome	Autoría	Repositorio / URL	Licenza
	 Departamento de microbioloxía	Magic Media de Canva	Canva IA	PD
	 Hemofilia	https://www.myupchar.com/en	Wikimedia Commons	This work is free and may be used by anyone for any purpose.
	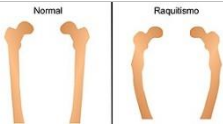 Raquitismo	Posible2006	Wikimedia Commons	CC BY-SA
	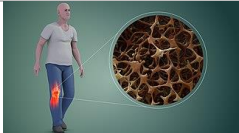 Osteoporosis in bones	www.scientificanimations.com	Wikimedia Commons	CC BY-SA
	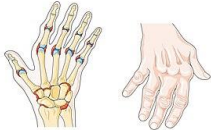 rheumatoid arthritis	Laboratoires Servier	Wikimedia Commons	This is an freely reusable image from SMART-Servier Medical Art , part of Laboratoires Servier .
	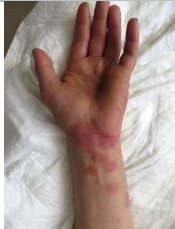 Allergic skin reaction to B group vitamins.	Afrobrazilian	Wikimedia Commons	CC BY-SA
	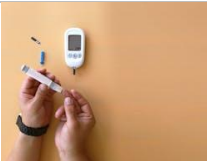 Diabetes	i-Sens USA	Pexels	PD
	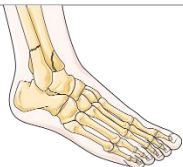 Ankle fracture	Laboratoires Servier	SMART-Servier Medical Art	CC BY-SA

CAPTURA	Nome	Autoría	Repositorio / URL	Licenza
	 Carcinoma	Laboratoires Servier	SMART-Servier Medical Art	CC BY-SA
	 depression	Mohamed Hassan	Pxhere	PD
	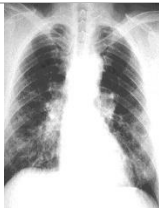 Asbestosis	Yale Rosen	Wikimedia Commons	CC BY-SA
	 Asma	Mohamed Hassan	Pxhere	PD
	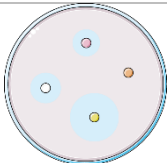 Antibiogram	Laboratoires Servier	SMART-Servier Medical Art	CC BY-SA
	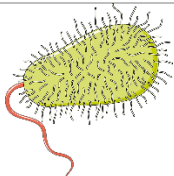 Bacterium	Laboratoires Servier	SMART-Servier Medical Art	CC BY-SA